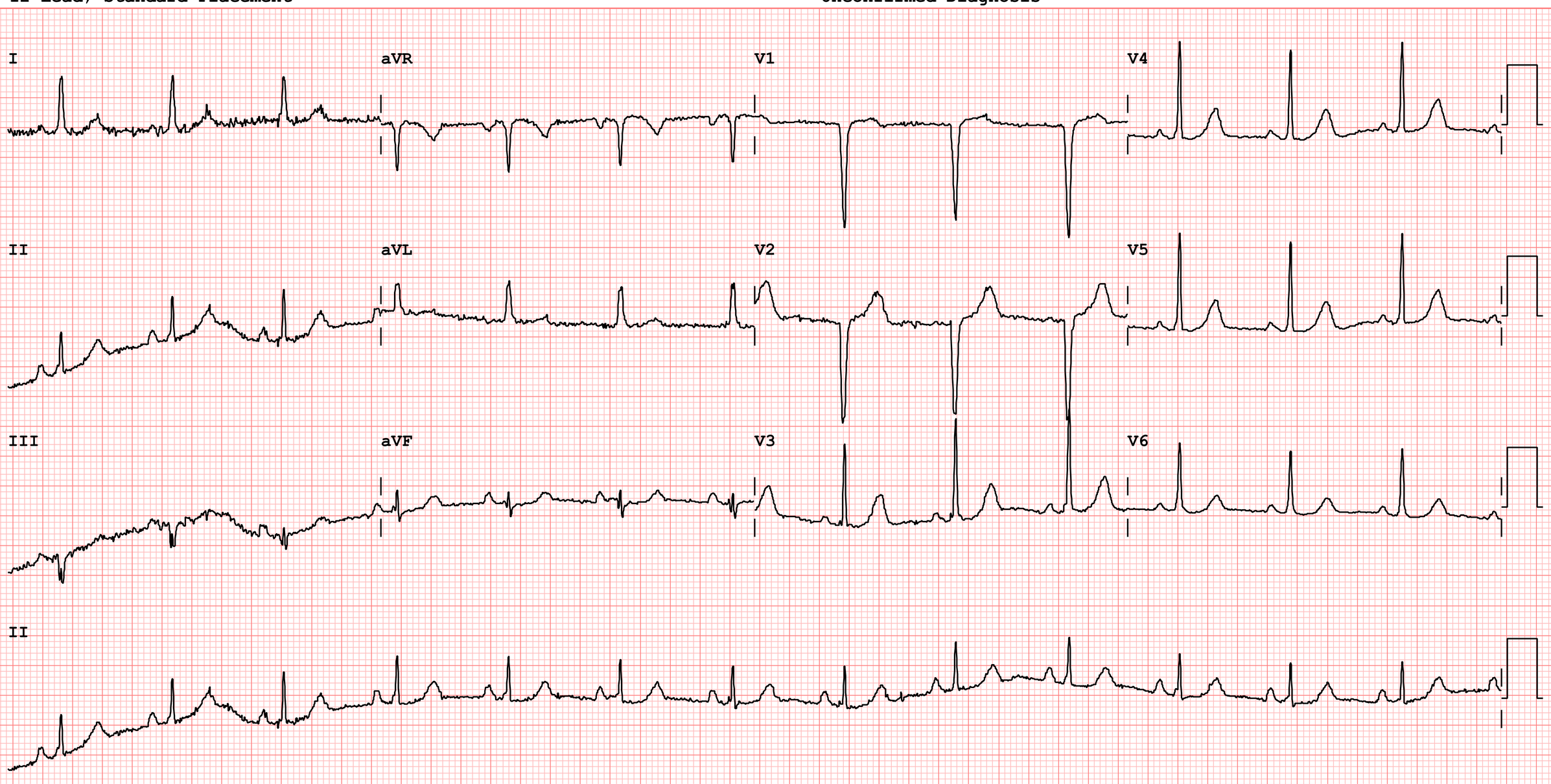
THATIPELLY VENKATARAMANAMMA 14/12/2022 11:33:57

75 Years Female SRINIVASA HEART CENTRE,HNK,WGL.

Rate	80	. SINUS RHYTHM.....normal P axis, V-rate 50- 99
RR	750	. INCOMPLETE LEFT BUNDLE BRANCH BLOCK.....QRSd>110mS, terminal axis(-90,-1)
PR	126	. PROBABLE LEFT VENTRICULAR HYPERTROPHY.....multiple LVH criteria
QRSD	111	. INFERIOR INFARCT, OLD.....Q >35mS, II III aVF
QT	363	. ANTERIOR Q WAVES, POSSIBLY DUE TO LVH.....Q >30mS, V1 V2 & LVH
QTcB	419	. BASELINE WANDER IN LEAD(S) II,III,aVR,aVL,aVF,V3
QTcF	400	
--AXIS--		
P	74	
QRS	-1	
T	42	

- ABNORMAL ECG -

12 Lead; Standard Placement Unconfirmed Diagnosis



Device: Speed: 25 mm/sec Limb: 10 mm/mV Chest: 10.0 mm/mV F 60~ 0.15-150 Hz 100B CL P?